MP Debray

Femme, 45 ans
Bilan d'asthme







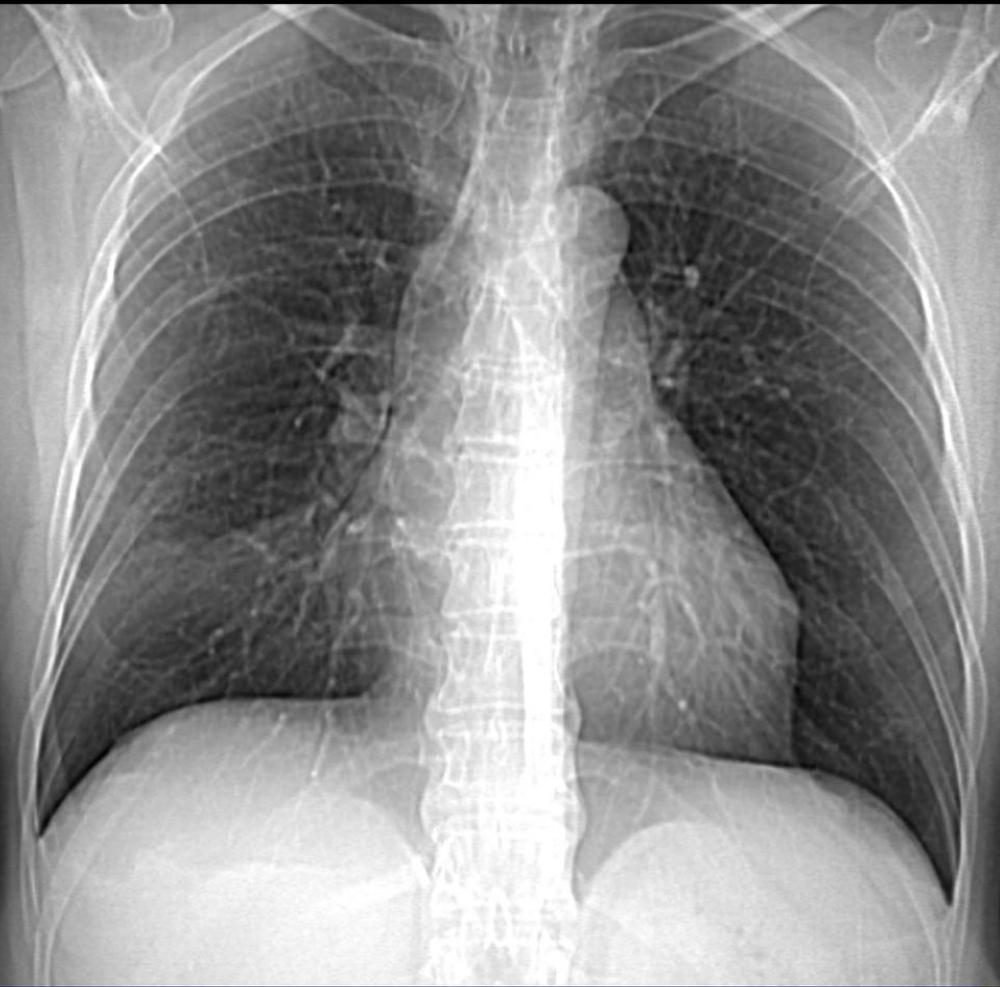

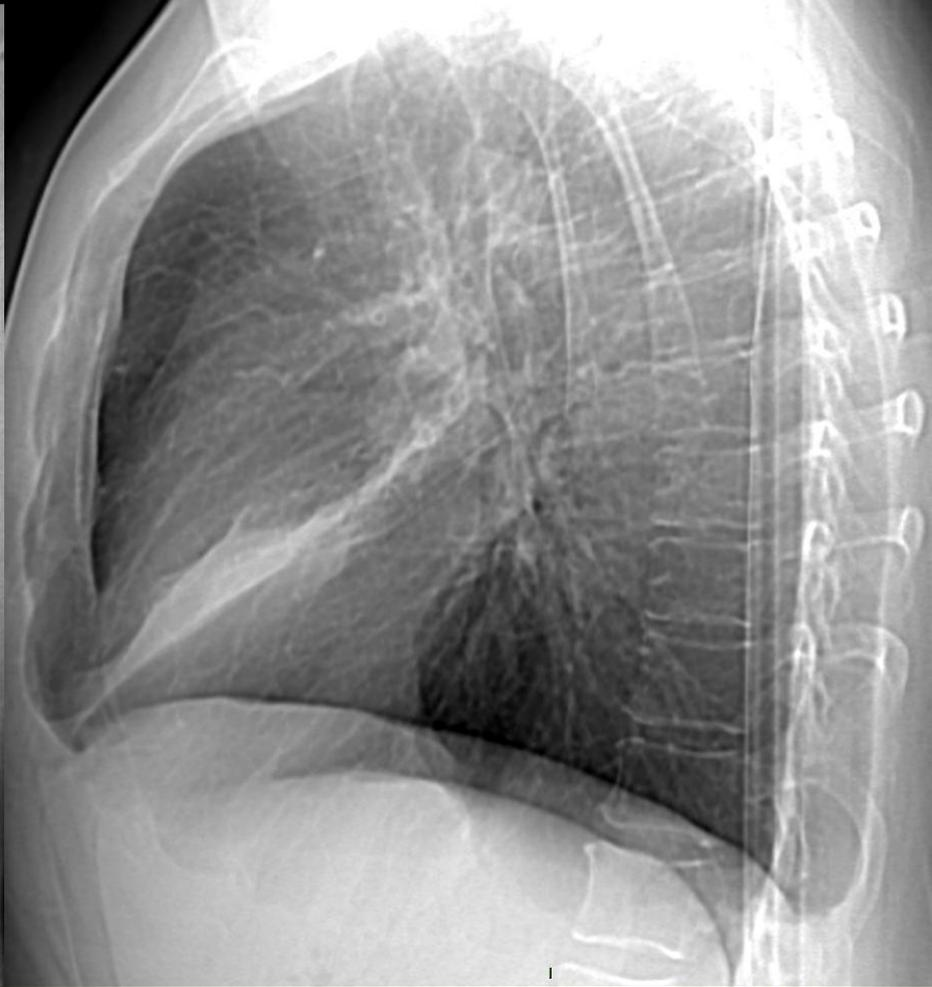

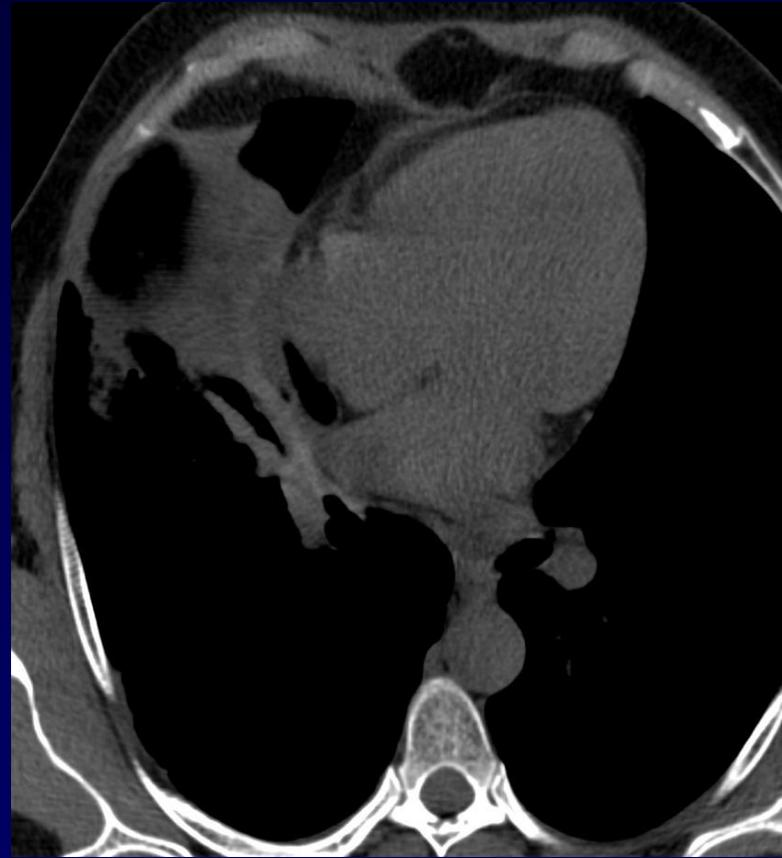

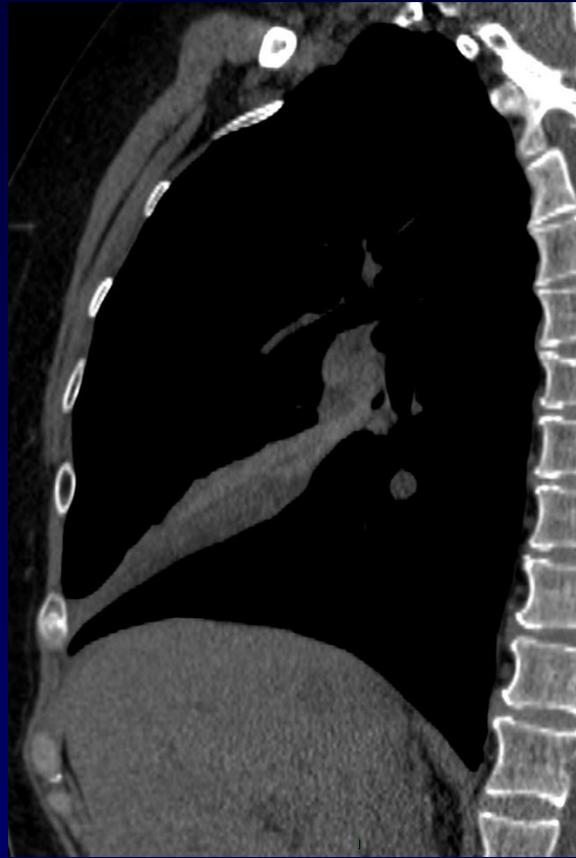

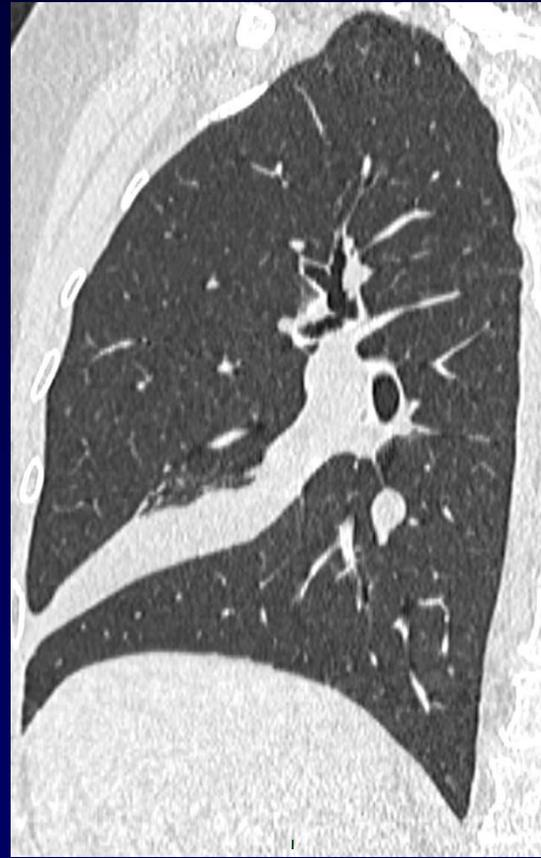

Diagnostic ?



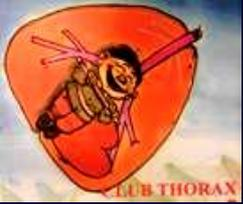

Diagnostic

Aspergillose bronchopulmonaire allergique

Impactions mucoïdes denses

Bronchectasies

Silva CIS. AJR2004;183:817-24

Ward. AJR1999;173:937-42